







infiammazione intestinale

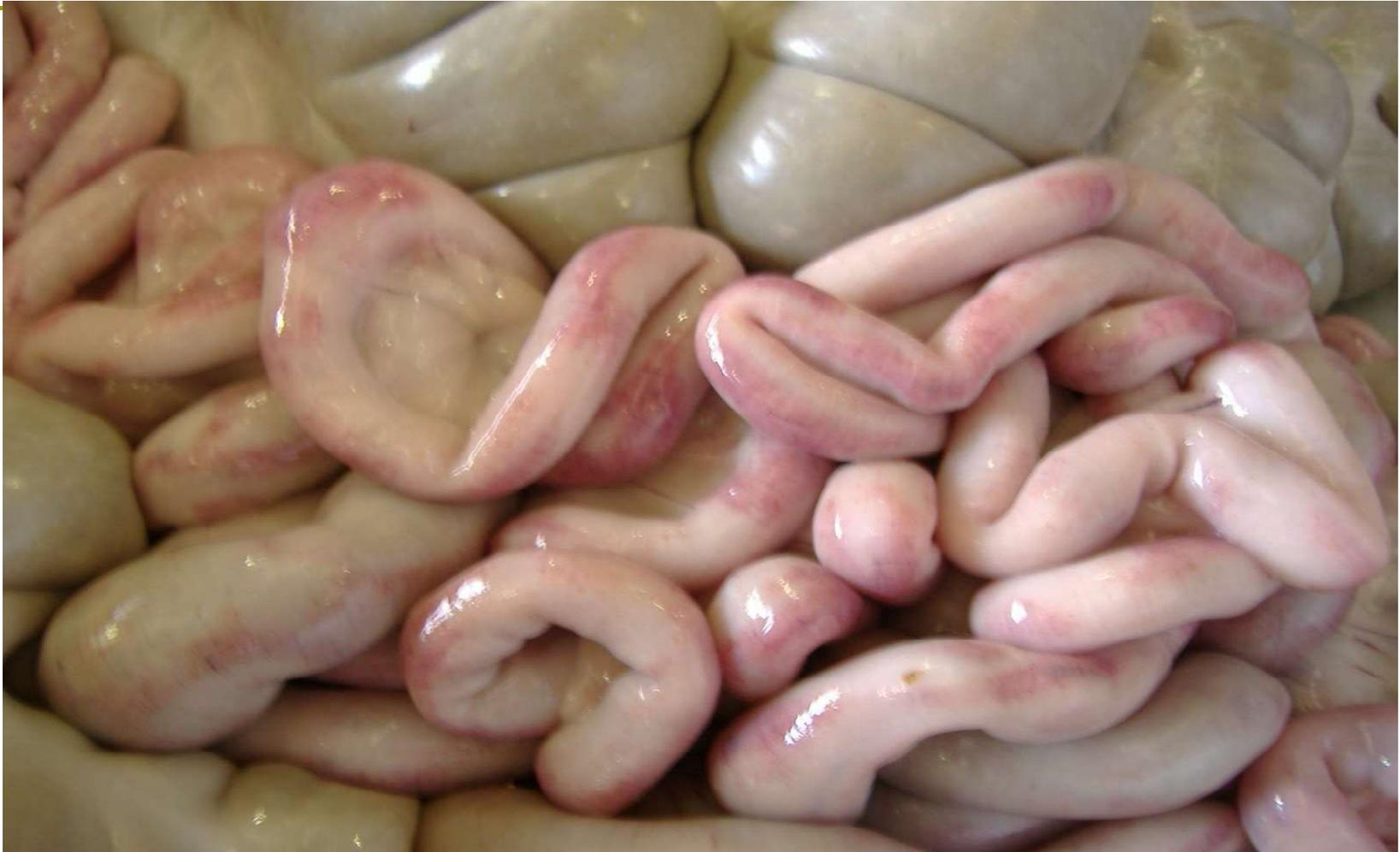

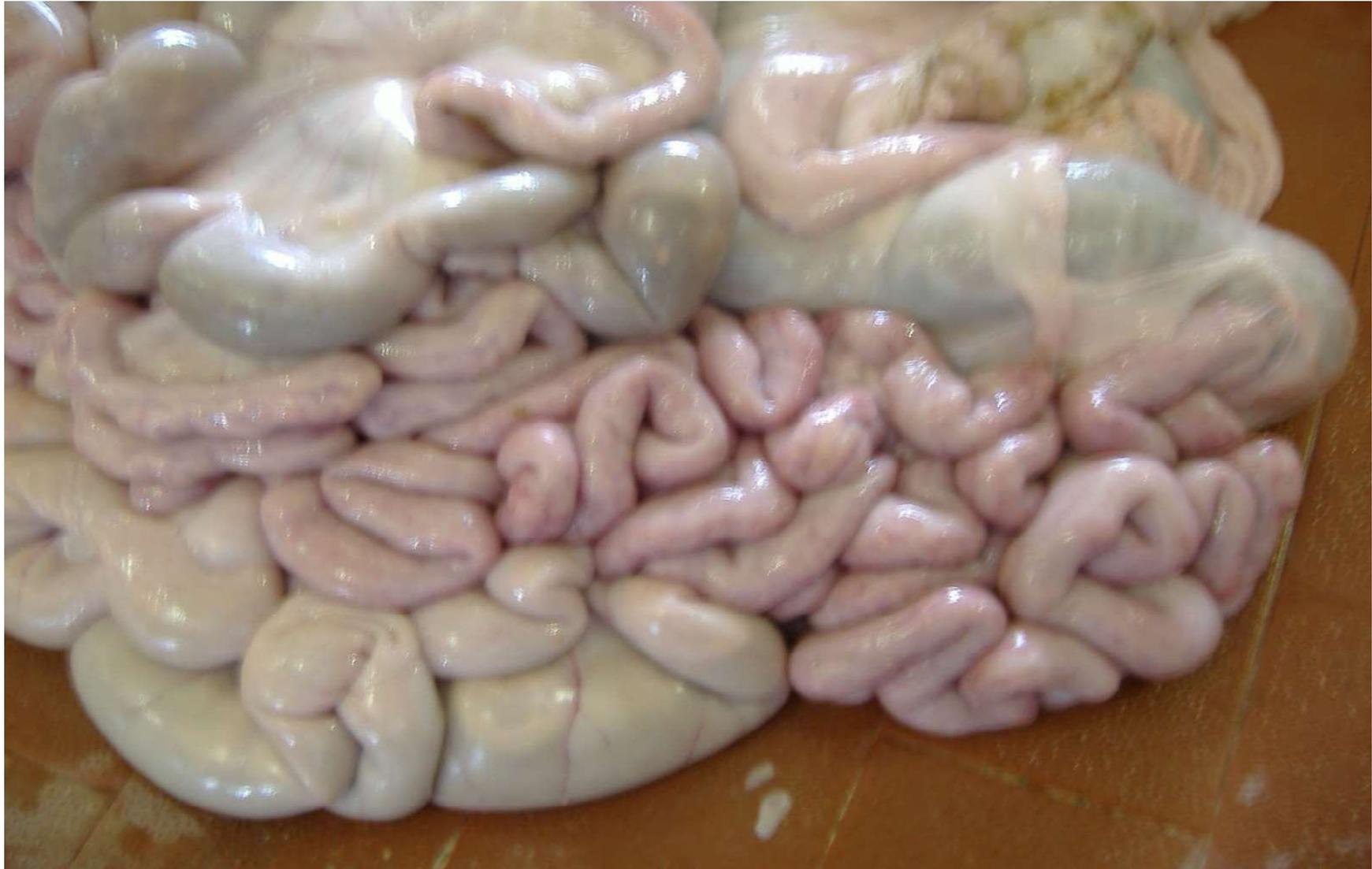

Epatite interstiziale



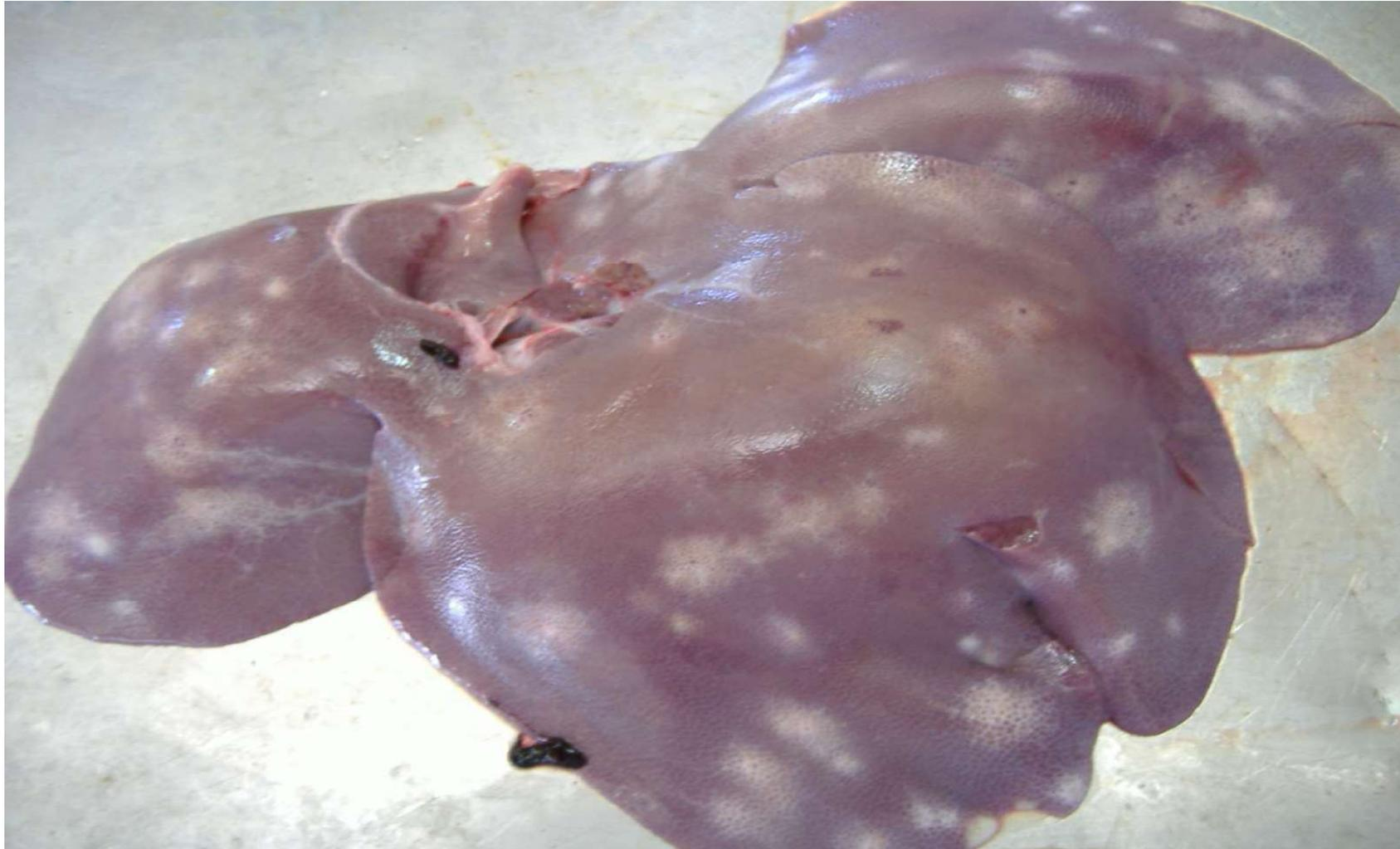

Reni normali



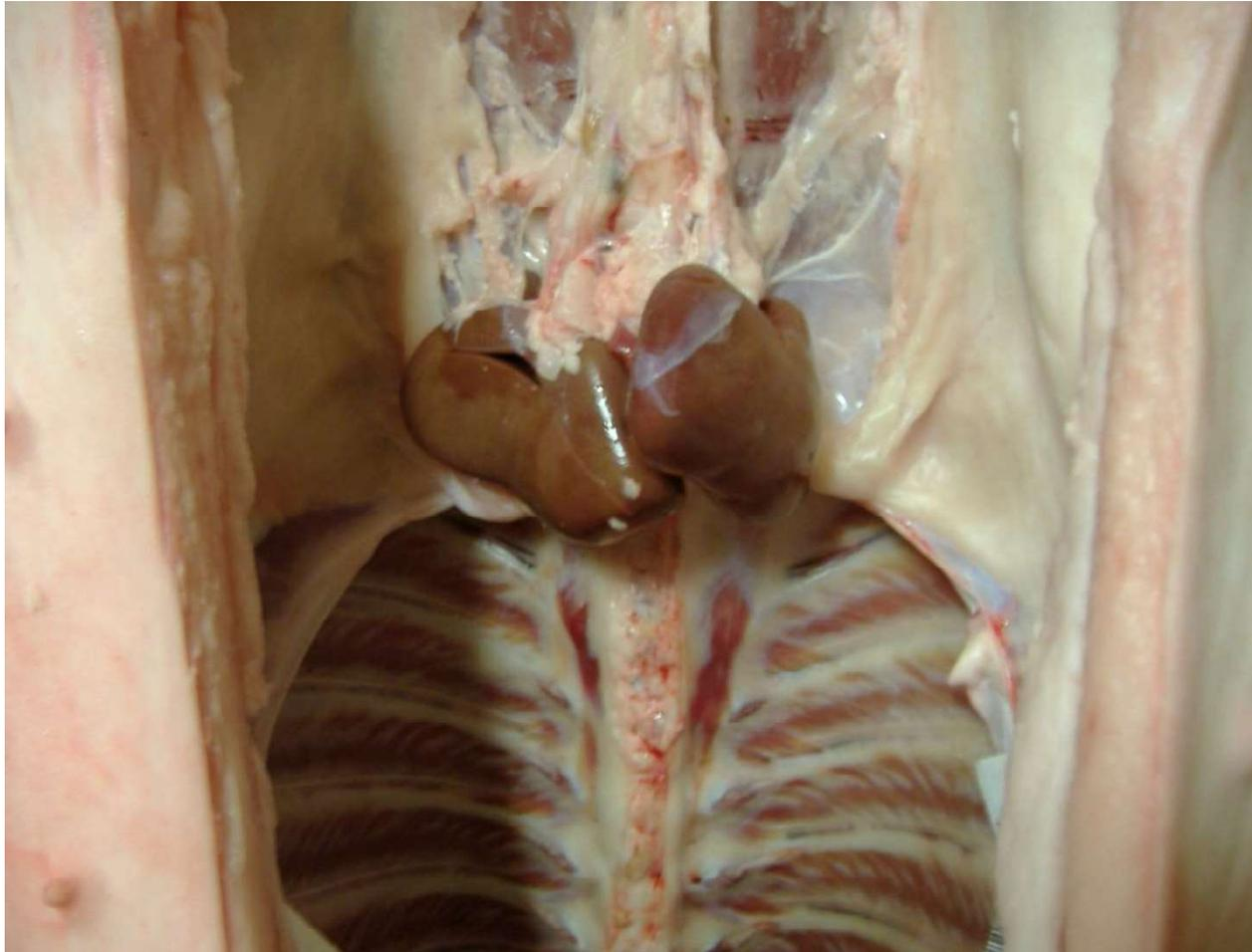

Renii con alterazione degenerativa

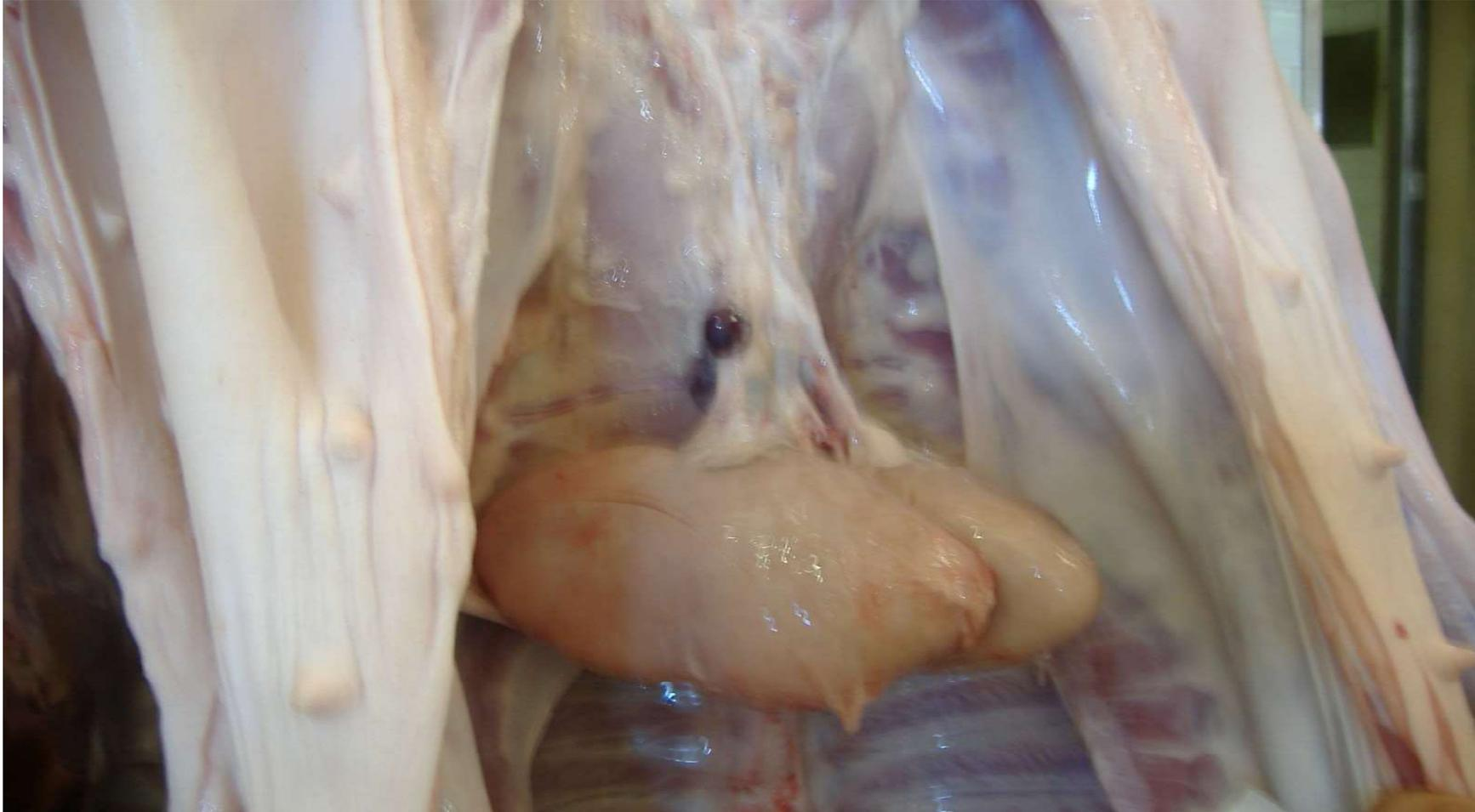

Reni con alterazione degenerativa

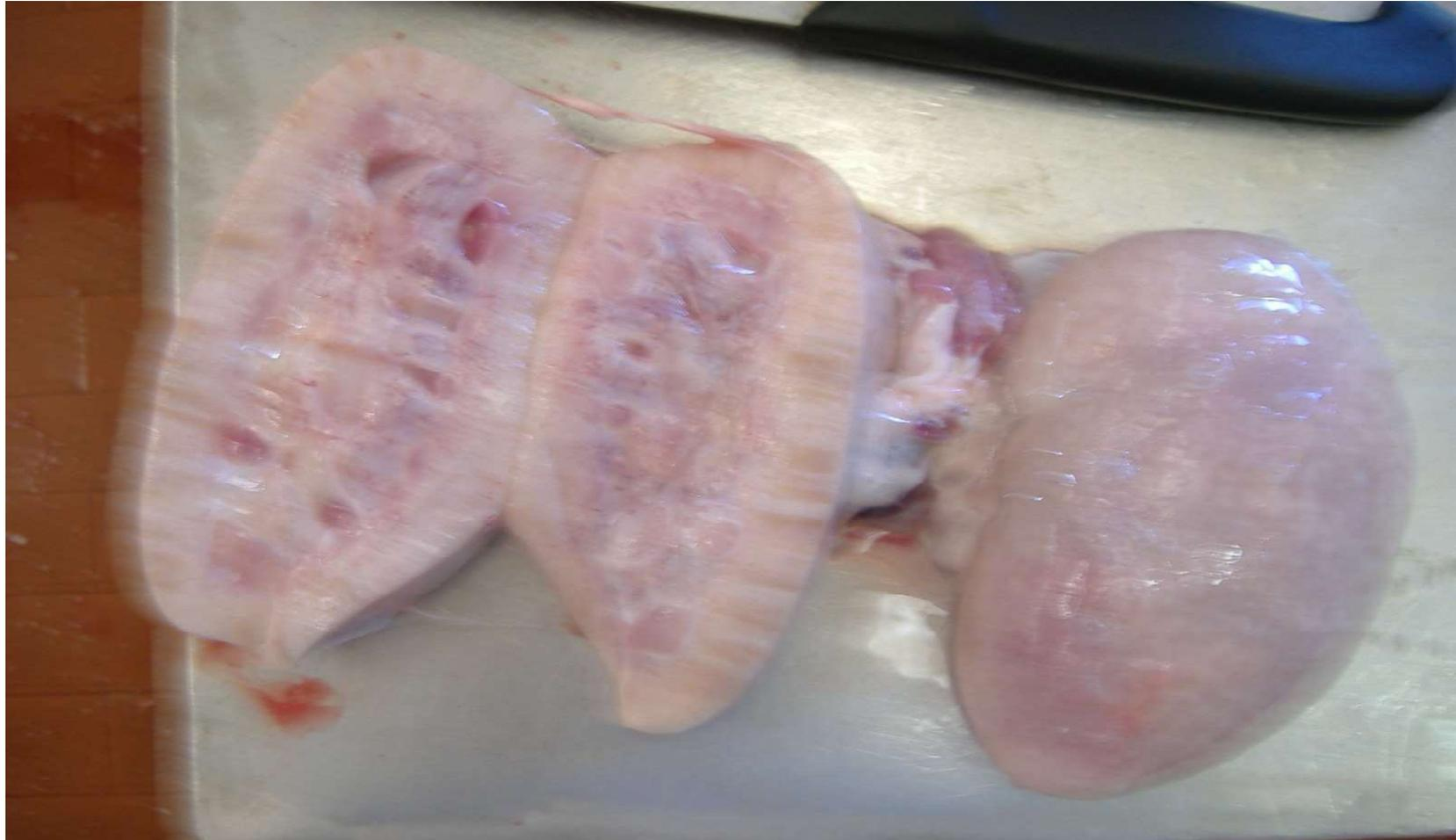

Rene peste suina









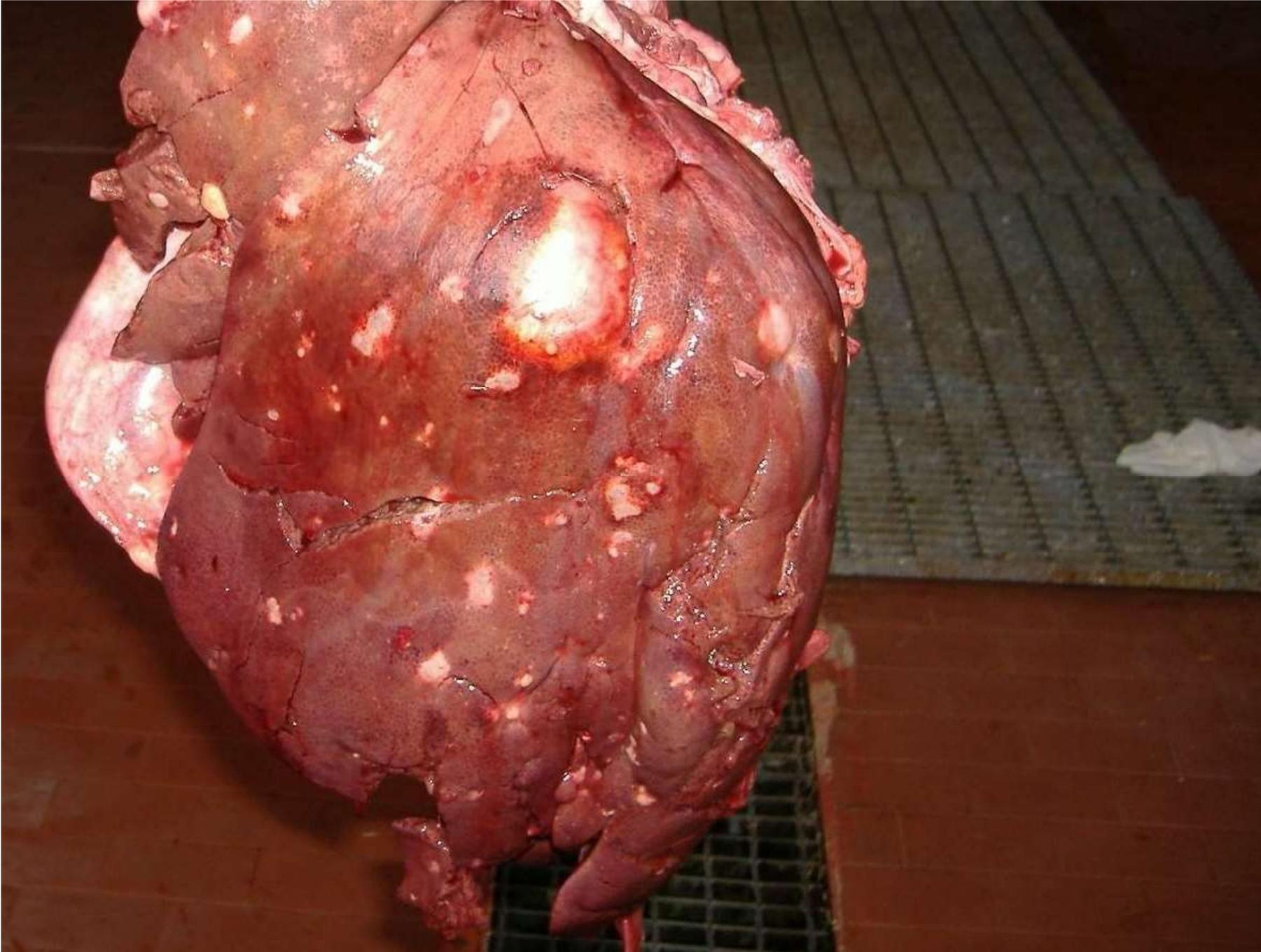

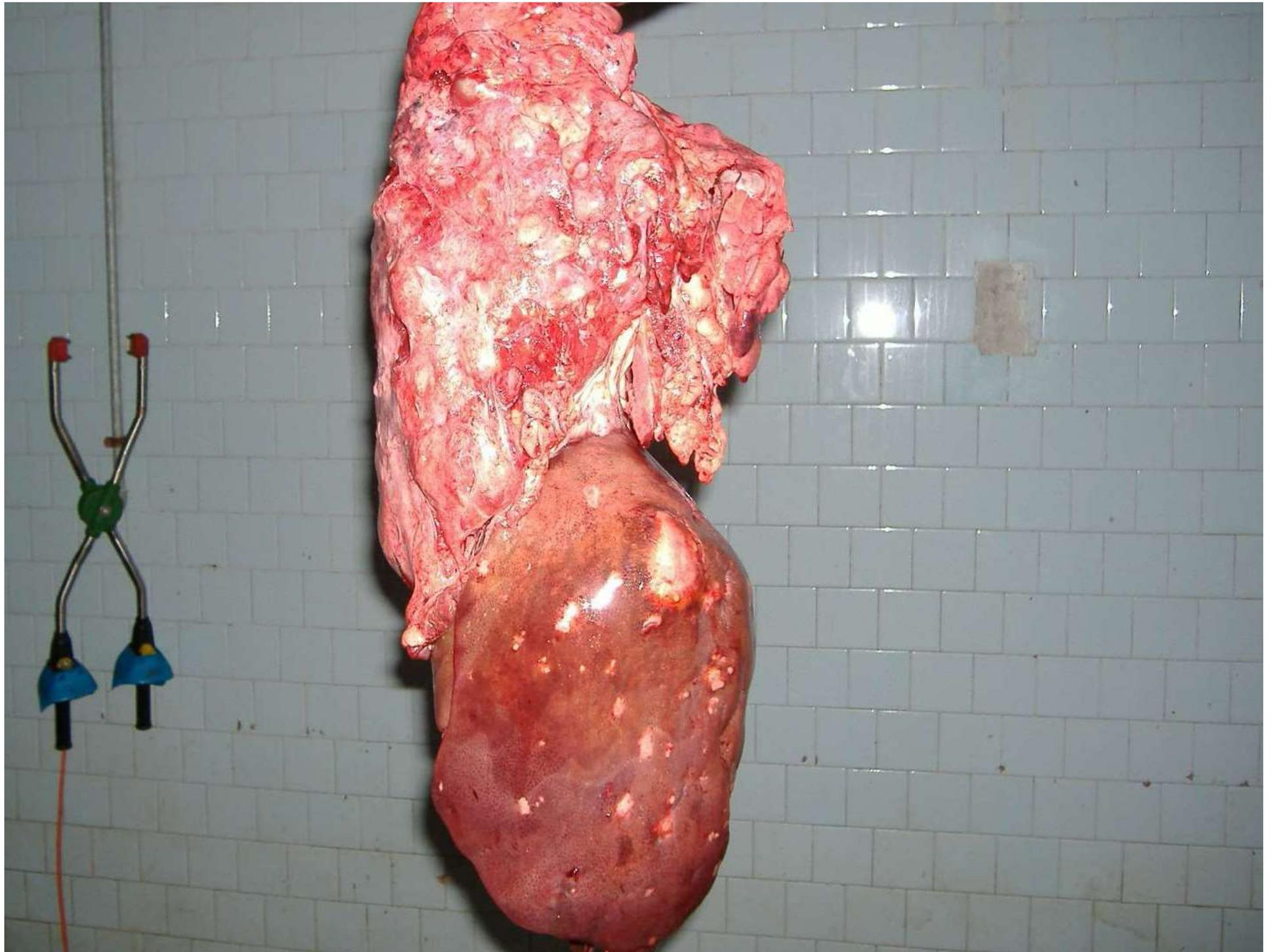

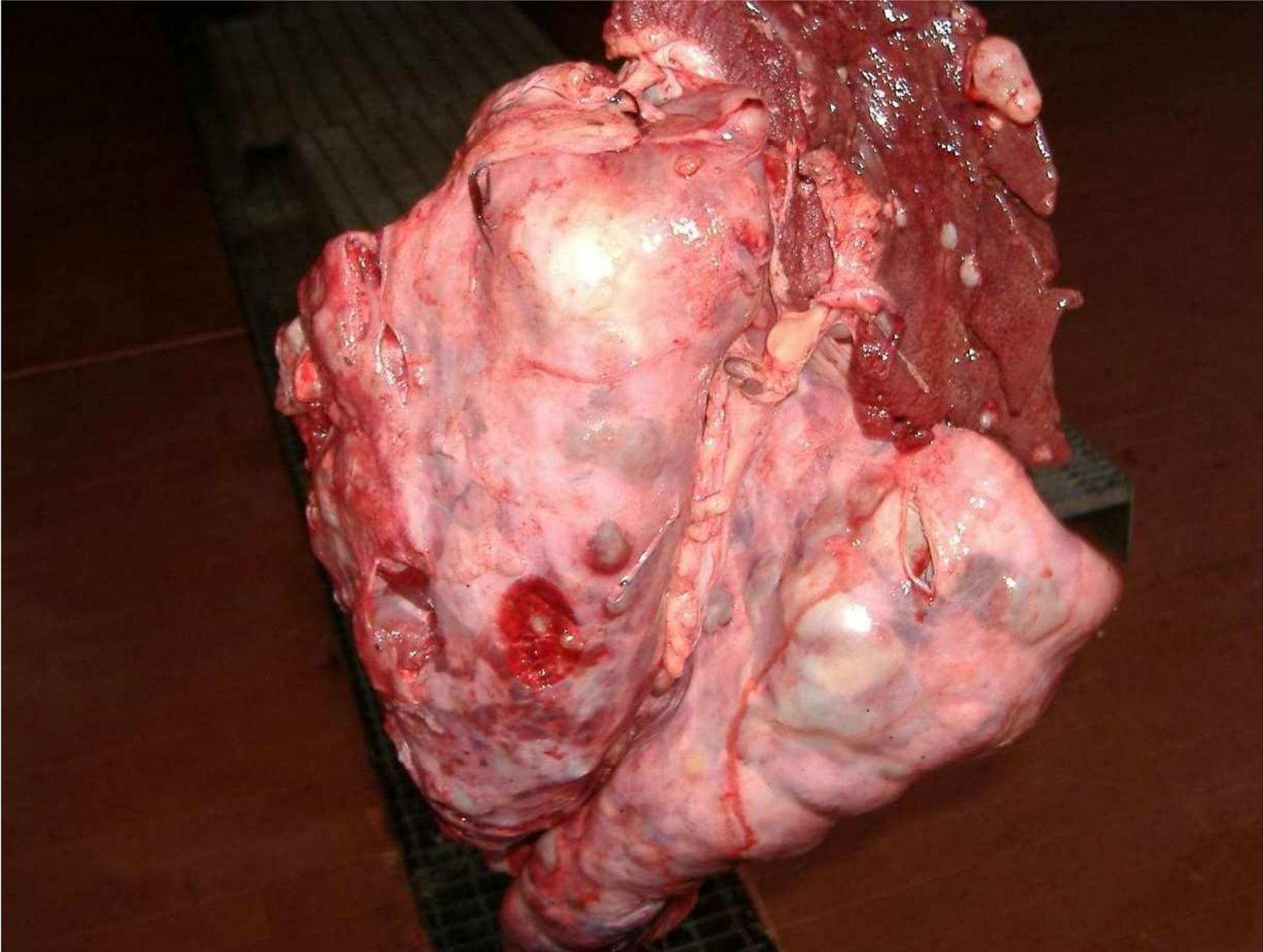

LARVE DI ESTRUS OVIS

TESTA CAPRIOLO



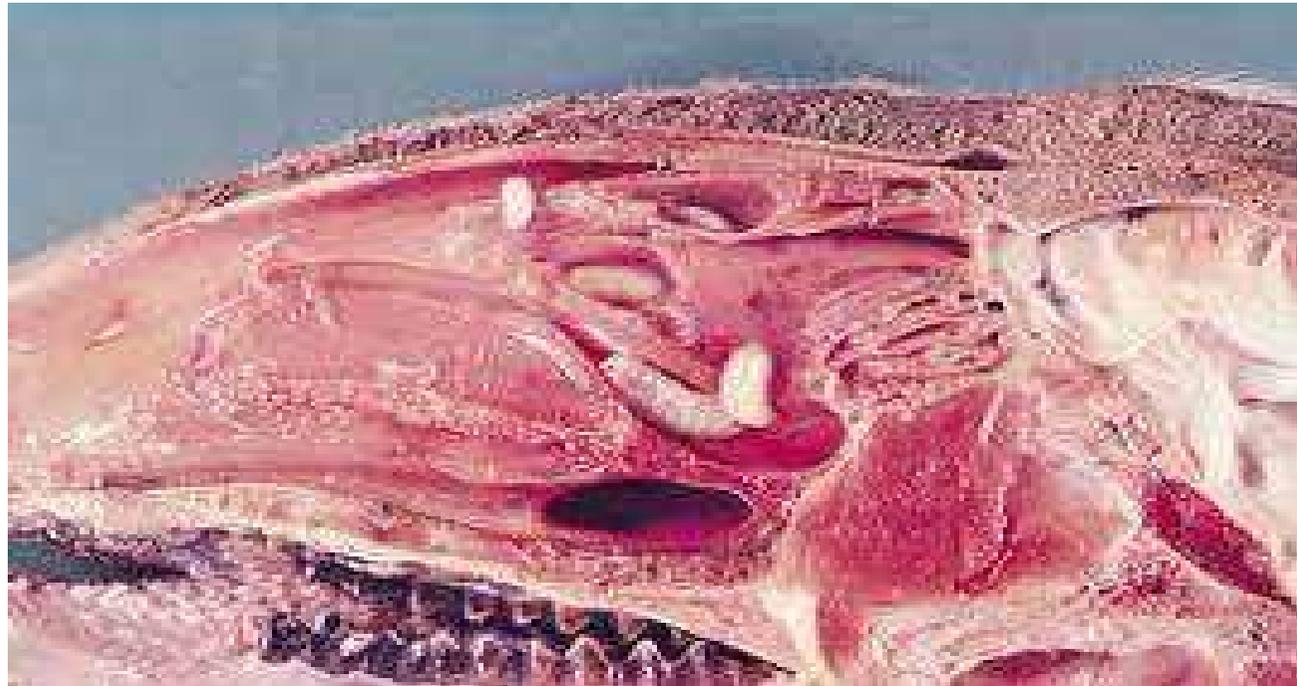

GRAZIE PER
L'ATTENZIONE

